

doi:10.1016/j.ultrasmedbio.2011.06.003

• Original Contribution

EFFECTIVENESS OF ESWT IN THE TREATMENT OF KIENBÖCK'S DISEASE

CRISTINA D'AGOSTINO,* PIETRO ROMEO,[†] ERNESTO AMELIO,[‡] and VALERIO SANSONE[†]

*Extracorporeal Shock Wave Unit, Istituto Clinico Humanitas, Rozzano, Italy; [†]Orthopaedic Department of the Università degli Studi di Milano, Istituto Ortopedico Galeazzi, Milano, Italy; and [‡]Unità Funzionale Semplice Ricerca e Terapia con Onde d'Urto, Azienda Ospedaliera Universitaria Integrata di Verona, Verona, Italy

(Received 23 December 2010; revised 25 May 2011; in final form 1 June 2011)

Abstract—Kienböck's disease is a rare, painful disorder of the wrist that can seriously restrict the quality of life of patients who have the disease. Although a century has passed since the pathology was identified, its etiology is still uncertain, with mechanical, traumatic, vascular, and systemic factors all being advocated. Likewise, there is no consensus regarding treatment, and no approach—either conservative or surgical—has been demonstrated to yield significantly better outcomes. Extracorporeal shock wave treatment (ESWT) has been effective in stimulating fracture healing, and it has been adopted as a therapy to restore vascular supply in those bone conditions characterized by vascular impairment. We report our experience in treating 22 patients with Kienböck's disease at various stages with high-energy shock waves. Our results indicate that ESWT has a positive effect on pain and functional impairment of the wrist, and may delay surgical treatment. Further studies are necessary to understand the full potential of this therapeutic tool. (E-mail: valerio.sansone@unimi.it) © 2011 World Federation for Ultrasound in Medicine & Biology.

Key Words: Kienböck's disease, Osteonecrosis, Lunate, Extracorporeal shock wave treatment.

INTRODUCTION

The first description of this disease was presented in 1910 by the Austrian radiologist Robert Kienböck. Patients complained of pain, loss of mobility, and prominence in the area of the wrist, and radiographic evaluation showed isolated changes in the proximal aspect of the lunate, with eventual collapse and fragmentation of the bone. Since then, the natural history of this disease has not been clearly defined, although it is most frequently observed among young adult males (aged 20 to 40), and is characterized by a progressive alteration in the bone. In the disease's early stages, there is bone marrow edema and reduced blood supply to the lunate, which leads to lunate collapse and severe arthritic degeneration in the later stages. Although mechanical, anatomic and systemic mechanisms have all been implicated in the development of the disease, no specific etiologic mechanism has been identified. It is most likely that a complex interrelationship among all of these factors contributes to the disease process (Beredjiklian 2009). For this reason, a variety of treatments have been proposed, none of which have proved to be curative. The aim of treatment is to alleviate pain, improve function and limit the progression of the disease (Beredjiklian 2009). Treatment is primarily dictated by the patients' symptomatology and functional deficits, and the stage of development of the disease. Regardless of the stage at presentation, a trial of conservative treatment with splinting or casting combined with analgesic or antiinflammatory medication and physiotherapy is typically prescribed. However, none of these conservative treatments aim to address the vascular changes that characterize this condition. Surgical intervention is normally reserved for patients who have failed to find acceptable improvement in symptoms after conservative treatment. Various surgical procedures have been proposed, depending on the stage of pathological development and on anatomic variables such as ulnar variance and radial inclination. Proposed procedures include metaphyseal core decompression (Illarramendi and De Carli 2003), radial shortening (Salomon et al. 2000), ulnar lengthening (Kawoosa et al. 2007), conventional or pedicled vascular bone graft (Shi and Bishop 2002), arthrodesis of the carpal bones (Graner et al. 1966), proximal row carpectomy (Croog

Address correspondence to: Valerio Sansone, M.D., Orthopaedic Department, Università degli Studi di Milano, Istituto Ortopedico Galeazzi, Via Galeazzi 4, 20161 Milano, Italy. E-mail: valerio. sansone@unimi.it

and Stern 2008) and arthroplasty (Evans et al. 1986). However, as Innes and Strauch (2010) demonstrate in their systematic review of retrospective data from uncontrolled studies, no single treatment methodology described gives a statistically significantly better outcome. They also concluded that there are insufficient data to determine whether the outcomes of any intervention are superior to placebo or to the natural history of the disease. For this reason, research of alternative treatments such as ESWT is valuable. ESWT has been successfully used in the treatment of conditions that, in certain aspects, resemble Keinböck's disease, such as femoral head osteonecrosis (Wang et al. 2005). In this study, Wang et al. reported a significant reduction in subjective pain and extension of bone lesions of the femoral head. On the basis of these favorable clinical results, we performed a preliminary study that aimed to evaluate the effect of shock waves in the management of Kienböck's disease.

MATERIALS AND METHODS

From 2005–2009, 22 patients (16 male, 6 female) symptomatic for Kienböck's disease were treated with high-energy ESWT. The mean age of patients was 37.4 y (range, 23 to 55). All patients were clinically evaluated by a single examiner for pain according to a visual analog scale (VAS) with a score range of 0 = no pain to 10 = very severe pain; and also for range of motion (ROM) on four planes: dorsal flexion (DF), palmar flexion (PF), radial displacement (RD) and ulnar displacement (UD). The values were compared pre- and post treatment at follow-up. The follow-up program consisted of a clinical evaluation at 60 d, 180 d and one year post treatment, and then every six months for a maximum of four years. Patients also underwent magnetic resonance (MR) imaging pretreatment, and at 60 and 180 d.

Patients were graded according to the imaging classification of Lichtman (Allan et al. 2001). Twelve patients were classified at Stage I-normal bone architecture, normal morphologic patterns with a transversal zone of bone thickness. Four patients were classified at Stage II-increased bone density with normal dimensions, shape and position of the lunate. Three patients were classified at Stage IIIa-fragmentation and or collapse of lunate structure with proximal migration of capitate bone, and three patients at Stage IIIb-same alterations but with disruption of carpal architecture, eventually associated with scapho-lunate dissociation and scaphoid rotation. We had no Stage IV patients (the pathological changes of Stage IIIb with extensive carpal arthritis). Patients who were pregnant or undergoing treatment with oral anticoagulant drugs were excluded from the study. The Research Board of the Istituto Ortopedico Galeazzi IRCCS approved the research protocol, and all

patients participating in the study gave their informed consent.

The treatment program consisted of three individual sessions of shock wave therapy performed every 30 days, using an electromagnetic shock wave system with double ecografic and radiographic targeting (MODULITH[®] SLK Electromagnetic shock wave lithotripter, Storz Medical, Tägerwilen, Switzerland). At each treatment session, 4000 shocks were applied under local anaesthesia (Lidocaine 2% to 5 mL), at energy flux density of 0.35–0.40 mJ/mm² and at frequency 4 Hz/s. The affected wrist was dressed in a splint during treatment and for the following 15 d.

RESULTS

The mean VAS scores of the study population showed a marked improvement after treatment at 60 d, with a decrease of 4.52 points (8.25 pretreatment to 3.73 at 60 d; p < 0.001) in subjective pain (Fig. 1). At the one-year follow-up, VAS scores were still significantly improved when compared with the pretreatment scores (8.25 pretreatment, 5.07 at 1 year p < 0.001). Although the number of cases in the later stages (Stage II, IIIa and IIIb) was too small to be able to make statistically valid comparisons regarding the effect of the treatment at each individual stage of the disease, some general trends could be observed. The improvement was seen at all stages of the disease, although it was greatest among the Stage 1 cases (mean 8.5 pretreatment to 2.01 at 60 d), and the patients were able to resume most of their daily or working activities without needing a splint. The scores then remained constant or gradually worsened over time, although the deterioration was only statistically significant for the Stage 1 cases (p < 0.05).

The ROM measurements showed a similar trend, with a marked—if less dramatic—improvement between pretreatment and 60-d follow-up, and then a leveling off

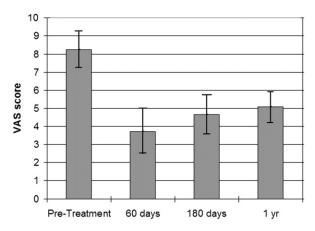

Fig. 1. Mean VAS scores for the total study population, with standard deviations, over the follow-up period.

or deterioration in values (Table 1). There was a statistically significant increase in ROM (p < 0.05) on all planes except UD before and after treatment at 60 d. The most significant improvement was in RD, which showed a statistically significant improvement (p < 0.05) between the mean values pretreatment and at one-year follow-up, although ROM in all planes improved over the course of follow-up (DF = $+7.3^{\circ}$, PF = $+7.8^{\circ}$, RD = $+5.5^{\circ}$, UD = $+0.7^{\circ}$).

The bone edema was observed as an area of low signal intensity on T2-weighted MR scans (Fig. 2). It was usually diffuse and involved the entirety of the lunate. MR imaging showed a noticeable reduction of the bone edema in all patients (Fig. 3), which corresponded to an improvement in pain and articular motion scores. When a well-defined necrotic area was present, a significant or complete reduction of peri-lesion edema was always observed, although no substantial change was seen in the necrotic area.

DISCUSSION

ESWT is successfully used in the treatment of various musculoskeletal conditions, including lateral epicondylitis, plantar fasciitis, calcified tendonitis of the shoulder and delayed union and nonunion of bone fractures (Speed 2004; Valchanou and Michailov 1991). The biochemical and metabolic effects of SW on living tissues have still not been fully clarified, even though both in vitro and in vivo studies have demonstrated that they can stimulate angiogenic activity (Wang et al. 2003; Nurzynska et al. 2008; Zimpfer et al. 2009). Further data suggest that the positive biological effects would be mediated mainly by the production of nitric oxide (Mariotto et al. 2009), proliferating cell nuclear antigen (PCNA) and vascular endothelial growth factor (VEGF) (Stojadinovic et al. 2008; Wang et al. 2004) or by improving the recruitment of circulating endothelial progenitor cells because of enhanced expression of chemo-attractant factors (Aicher et al. 2006). This pro-angiogenic effect of SW was also demonstrated in myocardial ischemic lesions (Fukumoto et al. 2006) and in cutaneous "complicated" wounds (Schaden et al. 2007).

Shock waves have also been used successfully in other bone vascular disorders (Wang et al. 2005). These authors report how a single high-energy treatment was more effective than core decompression and nonvascular fibular grafting in patients at early stages of osteonecrosis of the femoral head (ARCO stage I-II and III). The same authors (Wang et al. 2004) earlier reported that shock waves activate a local increase of transforming growth factor- β 1, VEGF-A and bone morphogenetic protein in osteoblasts, as well as being able to induce the growth and differentiation of mesenchymal stem cells toward

	Table 1. ROM scores over time for total population	population	
 Pretreatment	60 d (post treatment)	180 d (post treatment)	1 y (post treatment)
$35.7^{\circ} \pm 9.8^{\circ} \text{ (min } 20^{\circ}\text{-max } 55^{\circ}\text{)}$	$46.1^{\circ} \pm 10.5^{\circ} (\min 25^{\circ} - \max 60^{\circ})$	$43.4^{\circ} \pm 9.4^{\circ} \text{ (min } 20^{\circ}\text{-max } 55^{\circ}\text{)}$	$43^\circ \pm 10^\circ \text{ (min } 20^\circ\text{-max } 55^\circ\text{)}$
$32^{\circ} \pm 9.8^{\circ} (\min 15^{\circ} - \max 45^{\circ})$	$42^{\circ} \pm 9.6^{\circ} (\min 25^{\circ} - \max 60^{\circ})$	$40^{\circ} \pm 10.9^{\circ} (\min 20^{\circ} - \max 60^{\circ})$	$39.8^{\circ} \pm 8.4^{\circ} (\min 25^{\circ} - \max 55^{\circ})$
$9.3^{\circ} \pm 4.4^{\circ} (\min 5^{\circ} - \max 20^{\circ})$	$15.2^{\circ} \pm 3.6^{\circ} (\min 10^{\circ} - \max 20^{\circ})$	$15.2^{\circ} \pm 3.9^{\circ} (\min 10^{\circ} - \max 20^{\circ})$	$14.8^{\circ} \pm 3.3^{\circ} \text{ (min 10^{\circ}-max 20^{\circ})}$
$22.5^{\circ} \pm 5.9^{\circ} \text{ (min 10}^{\circ}\text{-max 30}^{\circ}\text{)}$	$25.7^{\circ} \pm 5.2^{\circ} (\min 15^{\circ} - \max 30^{\circ})$	$25.9^{\circ} \pm 5.2^{\circ} (\min 15^{\circ} - \max 30^{\circ})$	$23.2^{\circ} \pm 5.7^{\circ} \text{ (min 10^{\circ}-max 30^{\circ})}$

lane of movement

DF (0-60°) PF (0-60°) RD (0-20°) UD (0-30°) The values are given as the mean and standard deviation with the range in parentheses

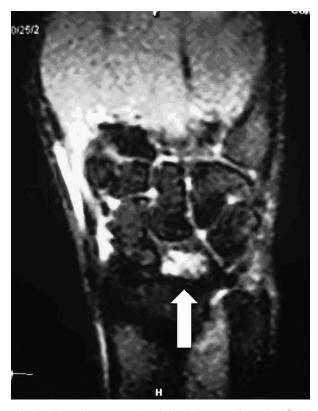

Fig. 2. Coronal NMR T2-weighted images for Kienböck's disease Stage I patient. Note the normal shape of the lunate before ESWT treatment. The arrow marks the increased bone marrow density (bone marrow edema).

osteoprogenitor cells. More recently, Tamma et al. (2009) reported that shock wave stimulation induces bone repair through the proliferation and differentiation of osteoblasts.

Furthermore, shock waves can have an immediate analgesic effect. This is thought to be a result of the desensitization of nociceptive fibers (Alves et al. 2009), although we should also consider the reduction in intraosseous pressure as a contributory factor in pain reduction. It has been shown that in hip osteonecrosis (Hoi Koo et al. 1999) and in various vascular pathologies of the wrist (including Kienböck's disease; Alam et al. 1999) the severity of pain is often strongly related to the degree of bone marrow edema (BME), which is caused by an impairment of the microvascular circulation. Often the reduction-or disappearance-of BME after shock wave treatment corresponds to a decrease in pain. This could imply a close relationship between the metabolic effects of SWs and their capability to induce the restoration of normal microvascular circulation.

The most satisfactory results in our study were in the VAS pain scores, and these were particularly pleasing when compared with those found in the literature. In all the studies analyzed by Innes and Strauch (2010) (which

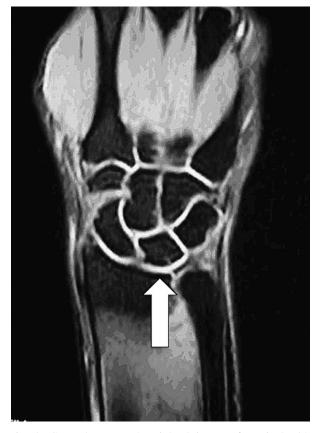

Fig. 3. Coronal NMR T2-weighted images for Kienböck's disease Stage I patient. Sixty days after treatment, the bone marrow edema is absent.

concerned patient cohorts of a similar size), a proportion of patients did not see any improvement in pain posttreatment, whereas all of our patients, regardless of stage, showed a marked, statistically significant and persistent decrease in pain. On the other hand, no patient in our study declared themselves completely pain free (VAS = 0), whereas a proportion of patients in all of the other studies analyzed did score an absence of pain. Unsurprisingly, the most significant improvement was seen in the Stage I patients, although these were the only cases that showed a statistically significant deterioration after 60-d follow-up. Our results for ROM were rather more erratic for all stages of the disease, with a wide range of values reported for patients at each stage of the disease and follow-up point. However, ROM did not decrease in any patient over the length of the study, and some patients saw a major improvement in functionality after treatment. When comparing with Innes and Strauch (2010), we analyzed ROM in four planes rather than a single aggregate value, but if our results are aggregated, then a statistically significant (p < 0.05) improvement was seen at all stages.

Because there is still debate on the optimal treatment for Kienböck's disease, the results of our study seem to demonstrate that ESWT should be considered a valid treatment option, particularly because of its noninvasive nature, the absence of side effects and its relatively low cost. There is agreement that an early diagnosis is fundamental, because the purpose of treatment is to arrest, or recover when possible, the progression of the pathology toward carpal collapse. The results we observed encourage us to increase the use of ESWT in the treatment of Kienböck's disease in its early stages. Moreover, SW may be a valid palliative therapy for treating the symptoms of patients in the advanced stages of the disease.

CONCLUSIONS

In our study, we observed a long-lasting pain reduction and a less significant recovery of the ability to articulate. However, what seems most interesting was the association between pain reduction and the resolution of the BME. Shock wave treatment is a new frontier in modern medicine, and more research is needed to investigate the full potential of this therapy. With regard to its application in the treatment of Kienböck's disease, further studies will be required to optimize the treatment protocols, and to understand fully the positive effects of SW.

REFERENCES

- Aicher A, Heeshen C, Sasaki K, Urbich C, Zehier A, Dimmeler S. Low energy shock wave for enhancing recruitment of endothelial progenitor cells. A new modality to increase efficiency of cell therapy in chronic hind limb ischemia. Circulation 2006;114:2823–2830.
- Alam F, Schweitzer ME, Xiao-Xian Li, Malat J, Hussain SM. Frequency and spectrum of abnormalities in the bone marrow of the wrist: MR imaging findings. Skeletal Radiol 1999;28:312–317.
- Allan CH, Joshi A, Lichtman DM. Kienbock's disease: Diagnosis and treatment. J Am Acad Orthop Surg 2001;9:128–136.
- Alves EM, Angrisani AT, Santiago MB. The use of extracorporeal shock wave in the treatment of osteonecrosis of femoral head: a systematic review. Clin Rheumatol 2009;28:1247–1251.

Beredjiklian PK. Kienböck's disease. J Hand Surg 2009;34:167-175.

- Croog AS, Stern PJ. Proximal row carpectomy for advanced Kienböck's disease: Average 10-year follow-up. J Hand Surg 2008;33A: 1122–1130.
- Evans G, Burke FD, Barton NJ. A comparison of conservative treatment and silicone replacement arthroplasty in Kienböck's disease. J Hand Surg Br 1986;11:98–102.
- Fukumoto Y, Ito A, Uwatoku T, Matoba T, Kishi T, Tanaka H, Takeshita A, Sunagawa K, Shimokawa H. Extracorporeal cardiac shock wave therapy ameliorates myocardial ischemia in patients with severe coronary artery disease. Coron Artery Dis 2006;17: 63–70.

- Graner O, Lopes EI, Costa Carvalho B, Atlas S. Arthrodesis of the carpal bones in the treatment of Kienbock's disease. Painful fractures of the navicular and lunate bones with avascular necrosis and old fracturesdislocation of carpal bones. J Bone Joint Surg Am 1966;48:767–774.
- Hoi Koo K, Ahn IO, Kim R, Song RH, Jeong ST, Na BJ, Kim SJ, Cho SH. Bone marrow edema and associated pain in early stage osteonecrosis of the femoral head: Prospective study with serial MR Images. Radiology 1999;213:715–722.
- Illarramendi AA, De Carli P. Radius decompression for treatment of Kienböck disease. Tech Hand Up Extrem Surg 2003;7:110–113.
- Innes L, Strauch RJ. Systematic review of the treatment of Kienböck's disease in its early and late stages. J Hand Surg 2010;35-A:713–717.
- Kawoosa AA, Dhar SA, Mir MR, Butt MF. Distraction osteogenesis for ulnar lengthening in Kienbock's disease. Int Orthop 2007;31: 339–344.
- Mariotto S, Carcereri De Prati A, Cavalieri E, Amelio E, Marlinghaus E, Suzuky H. Extracorporeal shock wave therapy in inflammatory diseases. Molecular mechanisms that trigger anti-inflammatory action. Curr Med Chem 2009;16:2366–2372.
- Nurzynska D, Di Meglio F, Castaldo C, Arcucci A, Marlinghaus E, Russo S, Corrado B, De Santo L, Baldascino F, Cotrufo M, Montagnani S. Shock waves activate in vitro cultured progenitors and precursors of cardiac cell lineage from human heart. Ultrasound Med Biol 2008;34:334–342.
- Salomon J, Stanley JK, Trail IA. Kienböck's disease. Conservative management versus radial shortening. J Bone Joint Surg (Br) 2000;82-B:820–823.
- Schaden W, Thiele R, Kölpl C, Pusch M, Nissan A, Attinger CE, Maniscalco-Theberge ME, Peoples GE, Elster EA, Stojadinovic A. Shock wave therapy for acute and chronic soft tissue wounds: A feasibility study. J Surg Res 2007;143:1–12 [Epub 2007 Sep 27].
- Shi AY, Bishop TA. Pedicled vascularized bone grafts for disorders of the carpus: Scaphoid nonunion and Kienböck's disease. J Am Acad Orthop Surg 2002;10:210–216.
- Speed CA. Extracorporeal shock wave therapy in management of chronic soft-tissue conditions. J Bone Joint Surg (Br) 2004;86B: 165–171.
- Stojadinovic A, Elster AE, Khairul A, Douglas T, Mihret A, Zins S, Thomas AD. Angiogenic response to extracorporeal shock wave treatment in murine skin isografts. Angiogenesis 2008;11:369–380.
- Tamma R, dell'Endice S, Notarnicola A, Moretti L, Patella S, Patella V, Zallone A, Moretti B. Extracorporeal shock waves stimulate osteoblast activities. Ultrasound Med Biol 2009;35:2093–2100.
- Valchanou VD, Michailov P. High energy shock waves in the treatment of delayed and non-union of fractures. Int Orthop 1991;15:181–184.
- Wang CJ, Wang FS, Yang KD, Weng LH, Hsu CC, Huang CS, Yang LC. Shock wave therapy induces neovascularisation at the tendon-bone junction. A study in rabbits. J Orthop Res 2003;21:984–989.
- Wang CJ, Wang FS, Huang CC, Yang HD, Weng LH, Wang HY. Treatment of osteonecrosis of the femoral head, comparison of extracorporeal shock wave and core decompression and bone grafting. J Bone J Surg Am 2005;87A:2380–2387.
- Wang FS, Wang CJ, Huang HJ. RAS induction of superoxide activates ERK-dependent angiogenic transcription factor HIF-1 α and VEGF-A expressions in shock wave-stimulated osteoblasts. J Biol Chem 2004;279:10331–10337.
- Zimpfer D, Seyedhossein A, Holfeld J, Thomas A, Dumfarth J, Rosenhek R, Czerny M, Schaden W, Gmeiner M, Volner E, Grimm M. Direct epicardial shock wave therapy improves ventricular function and induces angiogenesis in ischemic heart failure. J Thorac Cardiovasc Surg 2009;137:963–970.